# Craniofacial features associated with fetal alcohol syndrome

## Facial features of FAS



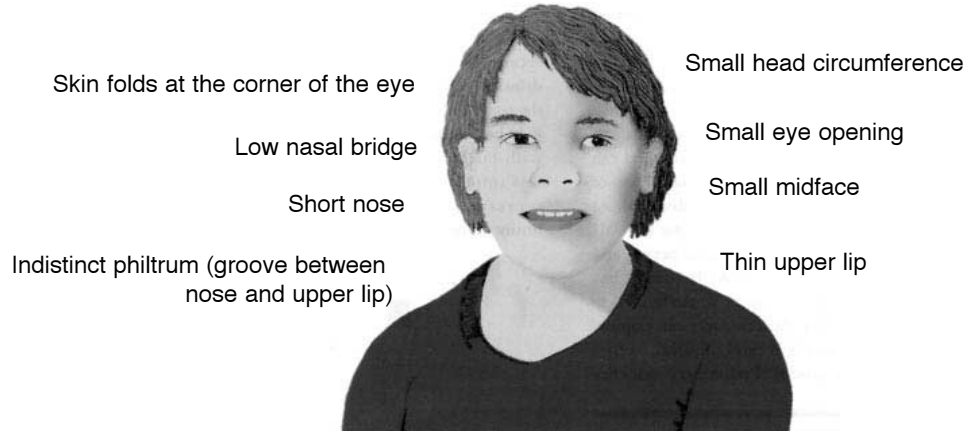

A characteristic pattern of mild facial anomalies, including small eye openings (i.e., short palpebral fissures), a thin upper lip, or flattened ridges between the base of the nose and the upper lip (i.e., a flattened philtrum) associated with FAS.

Source: Warren, K.R., and Foudin, L.L. Alcohol-related birth defects—The past, present, and future. *Alcohol Research & Health* 25(3):153–158, 2001.

Prepared: February 2005