Section of Freeze-Dried Human Lung Basically Normal Lung







Section of Freeze-Dried Human Lung Basically Normal Lung

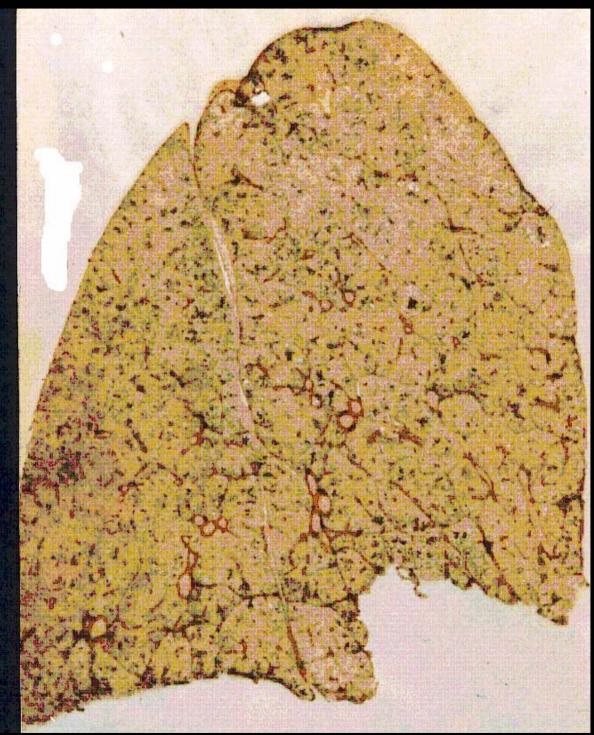





Section of Freeze-Dried Human Lung 78-Year-Old Basically Normal Lung

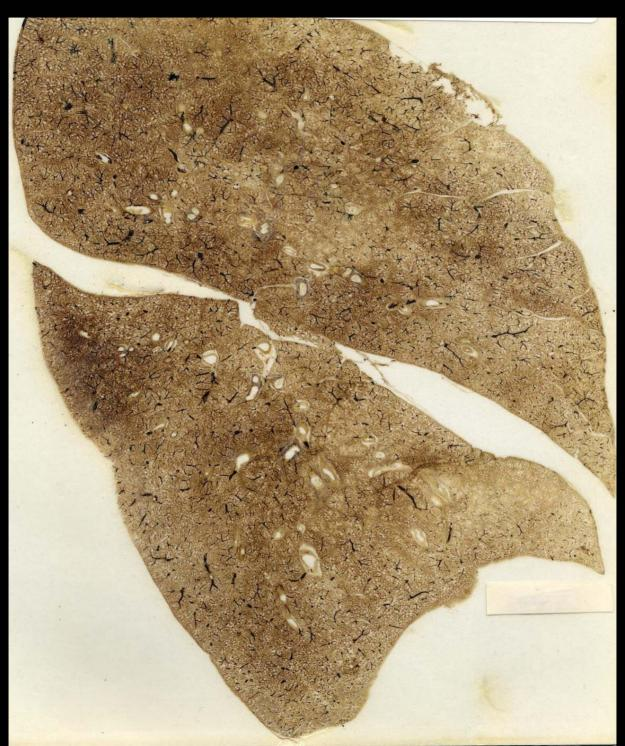





Section of Freeze-Dried Human Lung Coal Worker Coal Workers' Pneumoconiosis (Black Lung Disease)

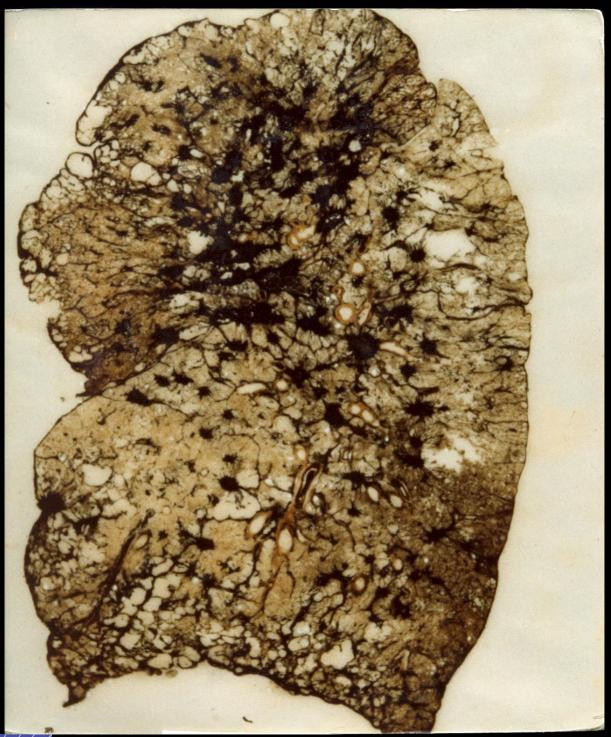





Section of Freeze-Dried Human Lung Coal Worker Coal Workers' Pneumoconiosis (Black Lung Disease) Progressive Massive Fibrosis

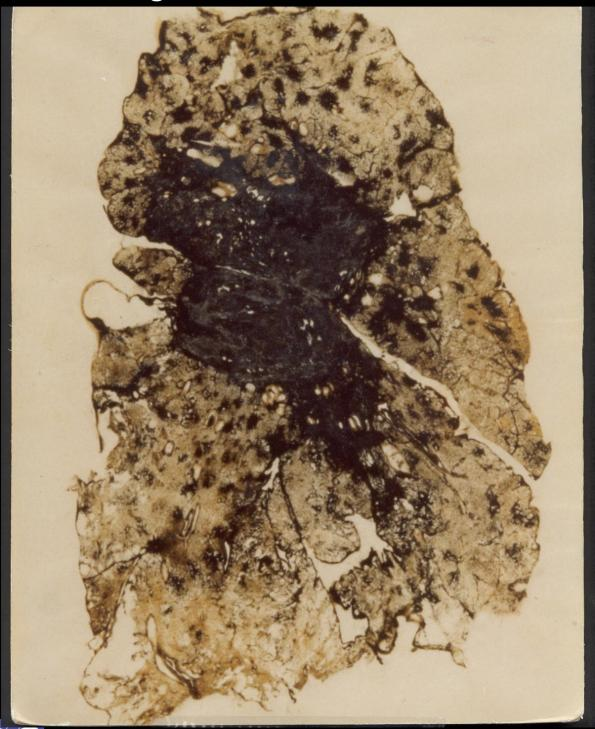





Section of Freeze-Dried Human Lung Underground Miner Coal Workers' Pneumoconiosis (Black Lung Disease)

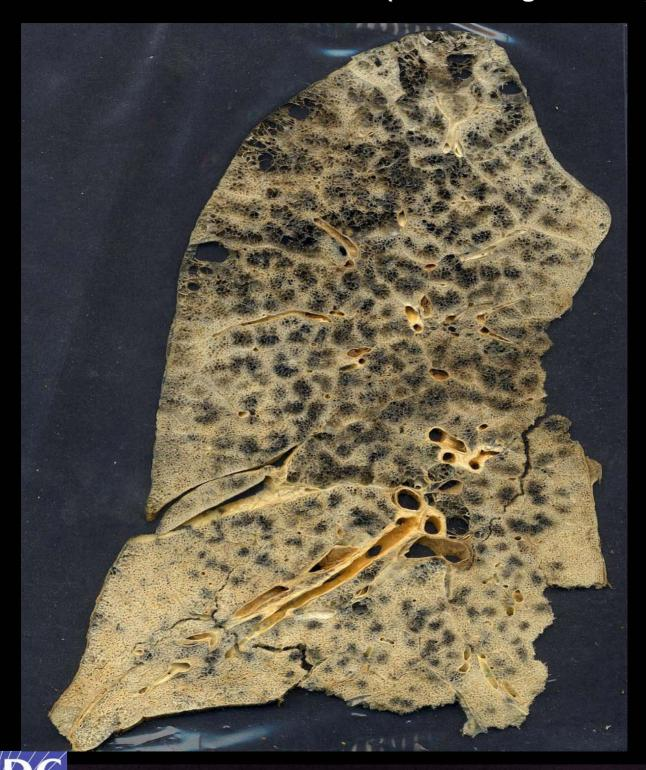



Section of Freeze-Dried Human Lung Underground Coal Miner Coal Workers' Pneumoconiosis (Black Lung Disease)

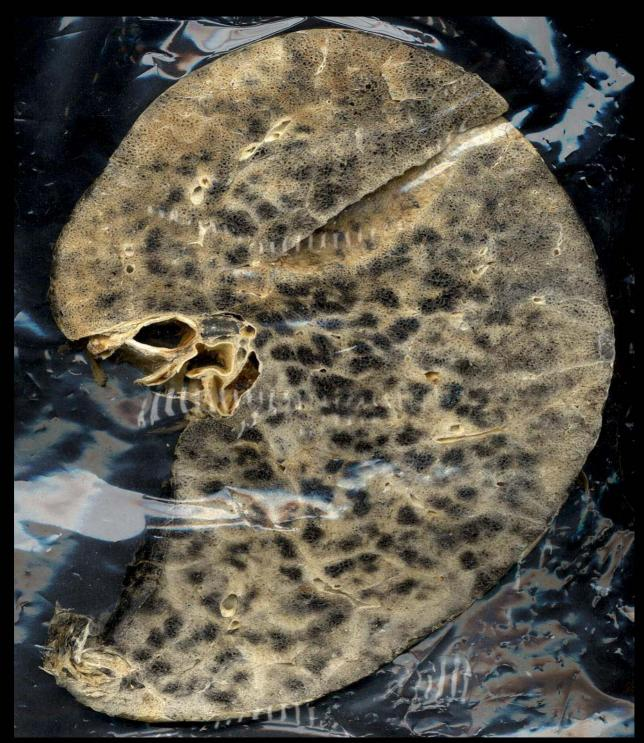





Section of Freeze-Dried Human Lung Non-Miner, Smoker Severe Emphysema

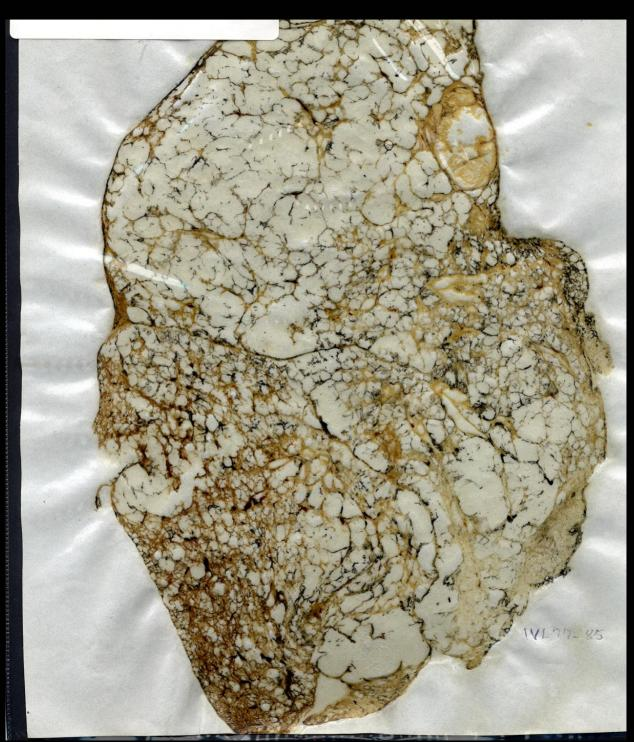





Section of Freeze-Dried Human Lung Heavy Smoker Emphysema







Section of Freeze-Dried Human Lung Heavy Smoker Emphysema

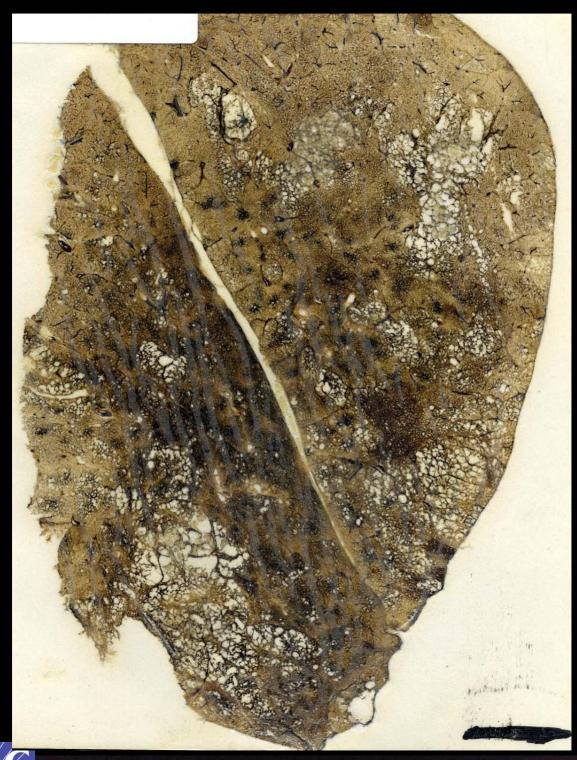



Section of Freeze-Dried Human Lung Asbestos Worker





SAFER · HEALTHIER · PEOPLE™

Section of Freeze-Dried Human Lung Emphysema Metastatic Cancer (Yellow Areas)

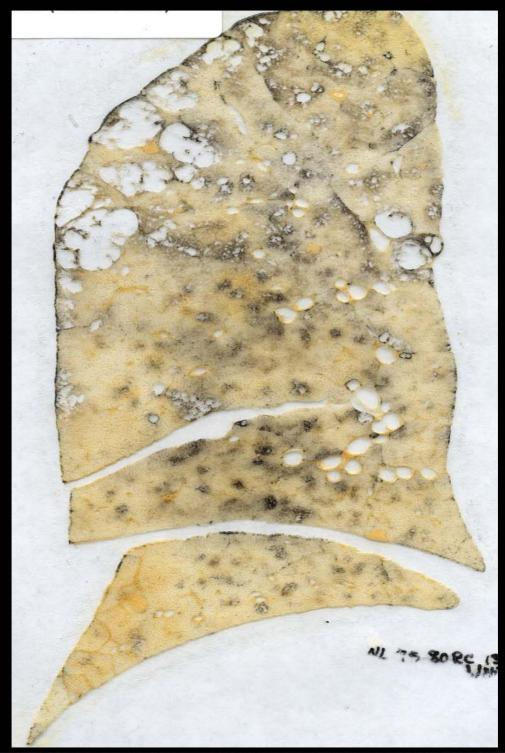





Section of Freeze-Dried Human Lung Asbestos Worker





Section of Freeze-Dried Human Lung Smoker, Non-Miner

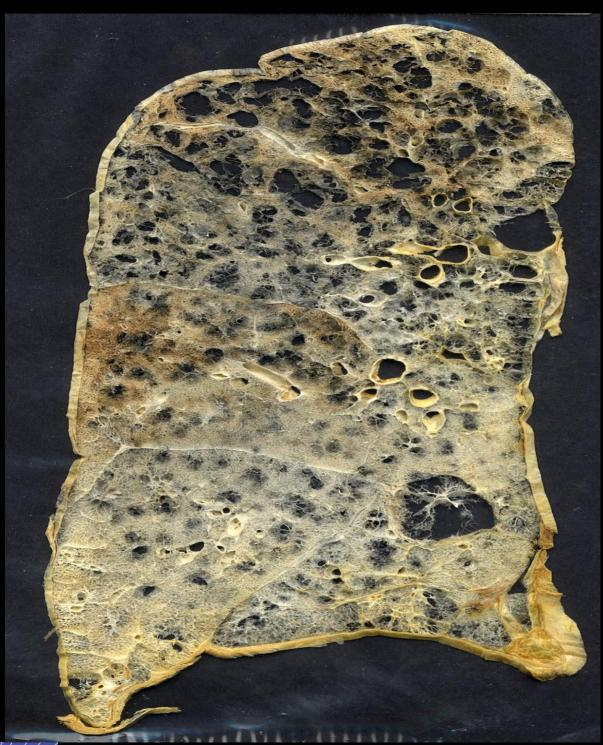





Section of Freeze-Dried Human Lung 75-Year-Old Coal Miner, 30+ Years Underground Coal Mining Coal Workers' Pneumoconiosis (Black Lung Disease) Coal Dust-Related Emphysema

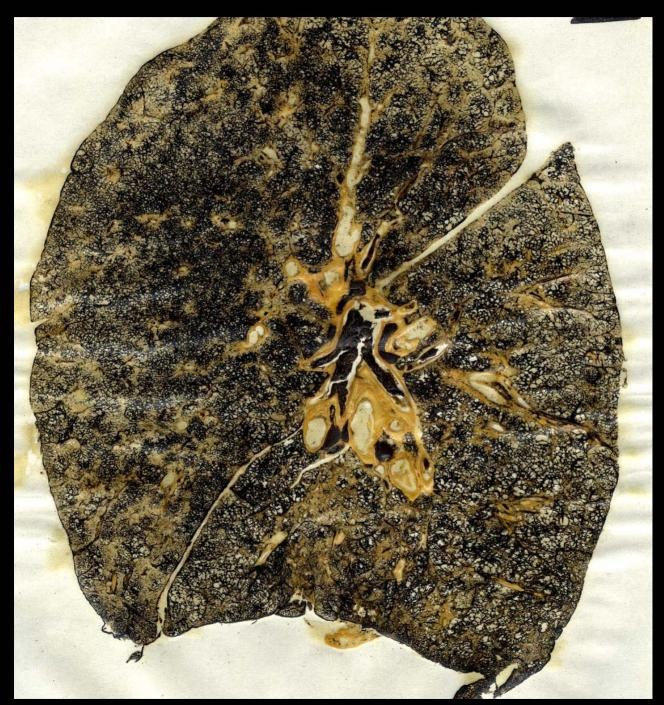





Section of Freeze-Dried Human Lung Smoker Silicosis, Early Progressive Massive Fibrosis

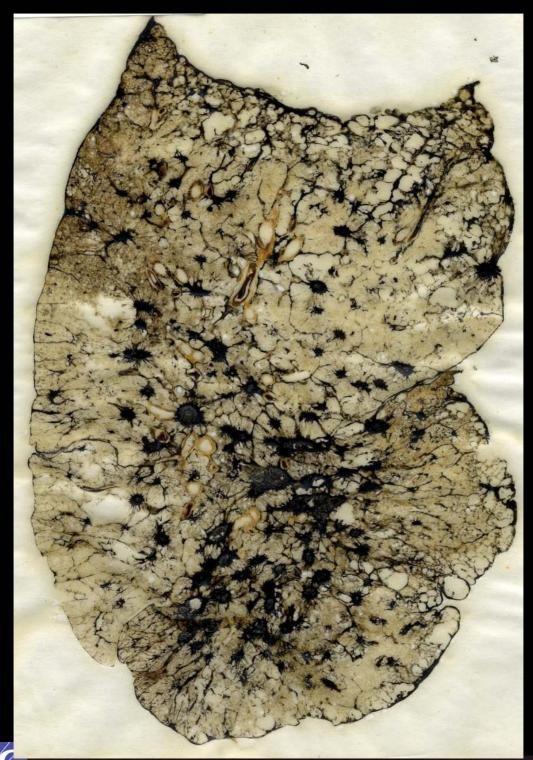



Section of Freeze-Dried Human Lung Silicosis

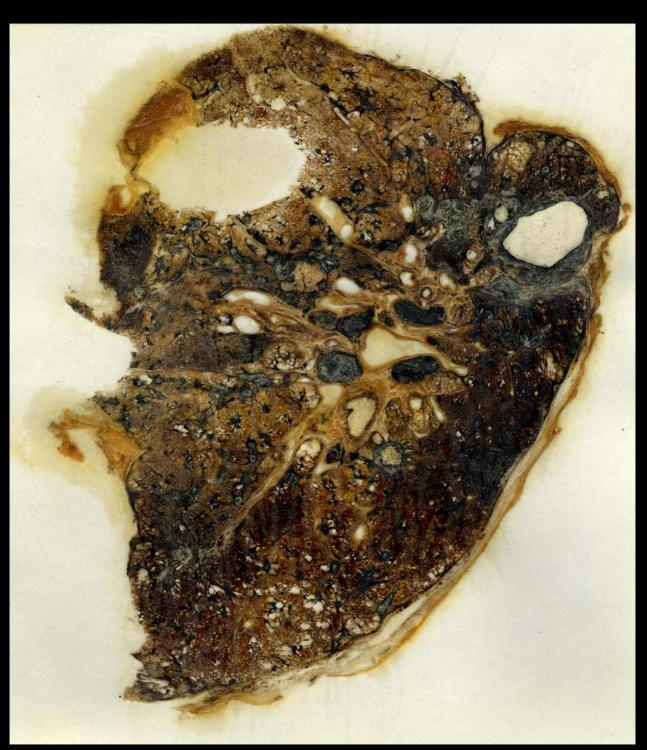





Section of Freeze-Dried Human Lung Silicosis



